

Department of Otorhinolaryngology

Faculty

Designation	Name & qualification
Head of Department	Dr. Dipak Desai. MS, DORL
Senior Resident	Dr. Smita Upadhyay. MS, DNB

Infrastructure and Equipments

- ENT OPD examination unit
- Operating Microscope
- Bronchoscopy set
- Endoscopy set (0°,30°,45°,70° endoscopes, with camera and monitor)
- Microdebrider

Services:

- Outpatient services – on alternate days
- In-patient services
- Emergency services- 24 X7
- Surgical procedures routinely performed



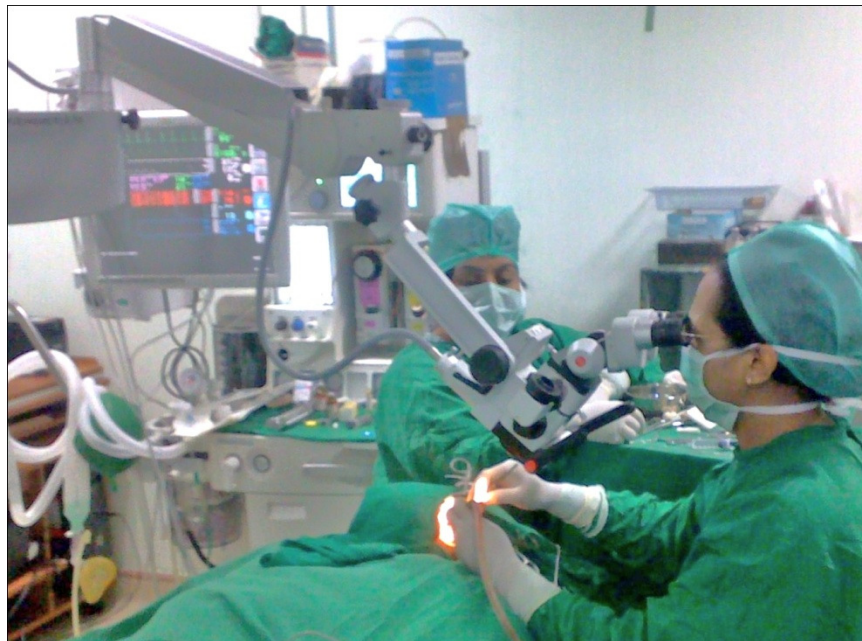

ENT Operating Microscope

- Micro-ear surgeries - myringotomy and grommet insertion, tympanoplasty, mastoidectomy, stapedotomy, facial nerve decompression

- Nasal surgeries: septoplasty, reduction of fracture nasal bone, Caldwell luc
- FESS(functional endoscopic sinus surgery) : polyps, DCR, CSF leak repair
- Head and neck: tracheostomy, tonsillectomy , branchial and thyroglossal cyst, submandibular gland excision, thyroidectomy, superficial parotidectomy
- Emergency procedures: incision and drainage of abscess, foreign body removal from ear, nose and throat.
- Microlaryngeal surgeries.

PUBLICATIONS:

1. Shaikh AM, Deshmukh S, **Upadhyay S**, Sharma A, Dabholkar JP . Giant intraoral dermoid cysts, case report and review of literature. Orissa journal of otolaryngology & HNS 2010;4(1): 48-50
2. **Upadhyay S**, Shaikh AM, Sharma A, Dabholkar JP . Kimura's disease: a rare cause of cervical lymphadenopathy, case report and review of literature. Bombay Hospital Journal vol. 52, no. 4 oct 2010.
3. **Upadhyay S**, Shaikh AM , Deshmukh S, Sharma A, Dabholkar JP. Venous vascular malformation of the tongue and floor of mouth presenting with an acute respiratory distress: case report. Orissa journal of otolaryngology & HNS 2010;4(2)
4. **Upadhyay S**, Sharma A , Mhashal S, Dabholkar JP. Spindle cell lipoma of the anterior triangle of the neck: a rare entity. Accepted for publication in the Brazilian journal of otorhinolaryngology
5. **Upadhyay S**, Sharma A , Tuljapurkar V, Dabholkar JP. Primary Tuberculous Osteomyelitis of the mandible mimicking a parotid fistula. Accepted for publication in the Brazilian journal of otorhinolaryngology